THOTA SRINIVAS 25/08/2021 11:55:37

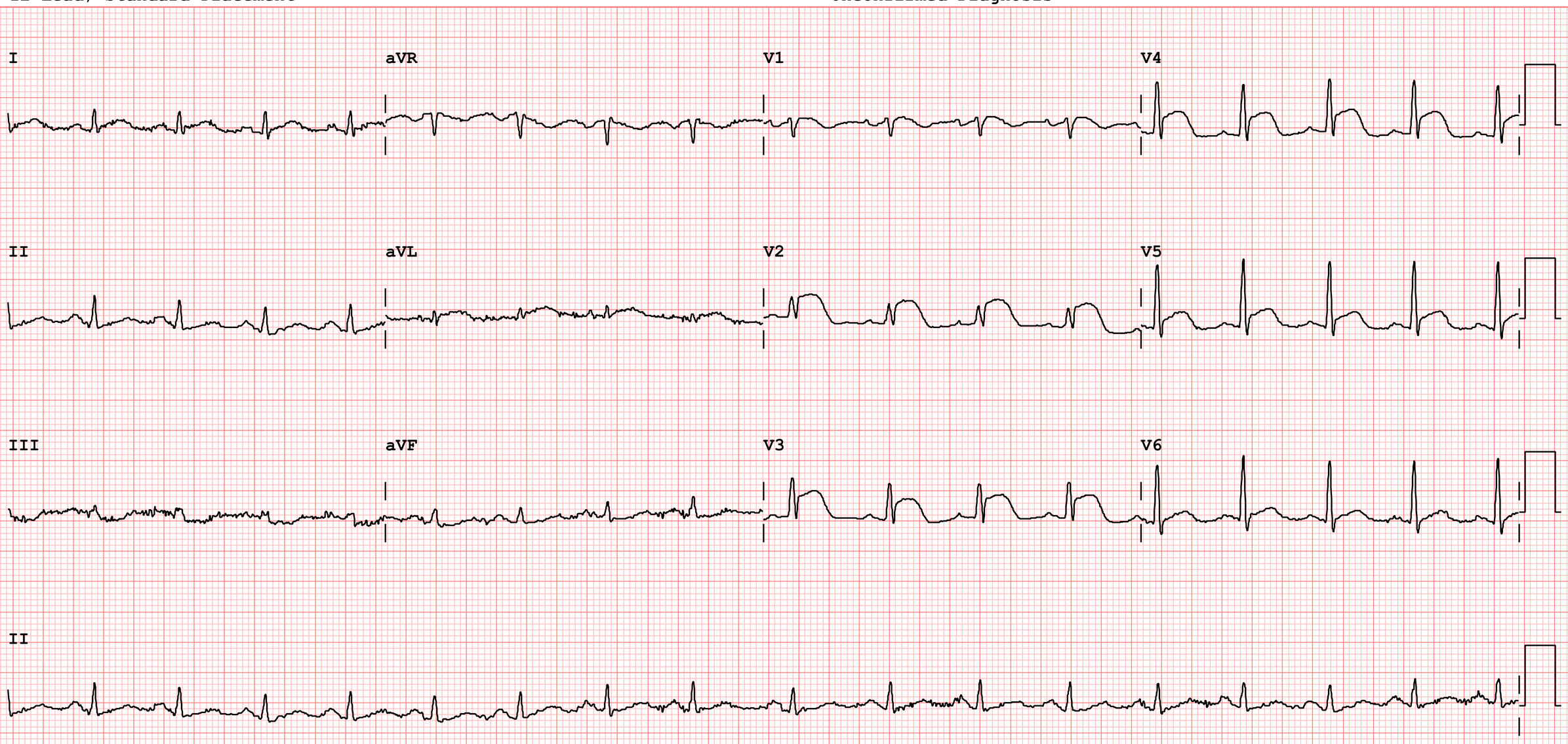
52 Years Male SRINIVASA HEART CENTRE,HNK,WGL.

Rate	103	. SINUS TACHYCARDIA	rate> 99
RR	583	. PROBABLE ANTEROLATERAL INFARCT, ACUTE	ST >0.15mV, V2-V6,I,aVL
PR	147		
QRSD	89		
QT	315		
QTcB	413		
QTcF	377		
--AXIS--			
P	57		
QRS	45		
T	4		

- ABNORMAL ECG -

>>> Acute MI <<<

12 Lead; Standard Placement Unconfirmed Diagnosis



Device: Speed: 25 mm/sec Limb: 10 mm/mV Chest: 10.0 mm/mV F 60~ 0.15-150 Hz 100B CL P?